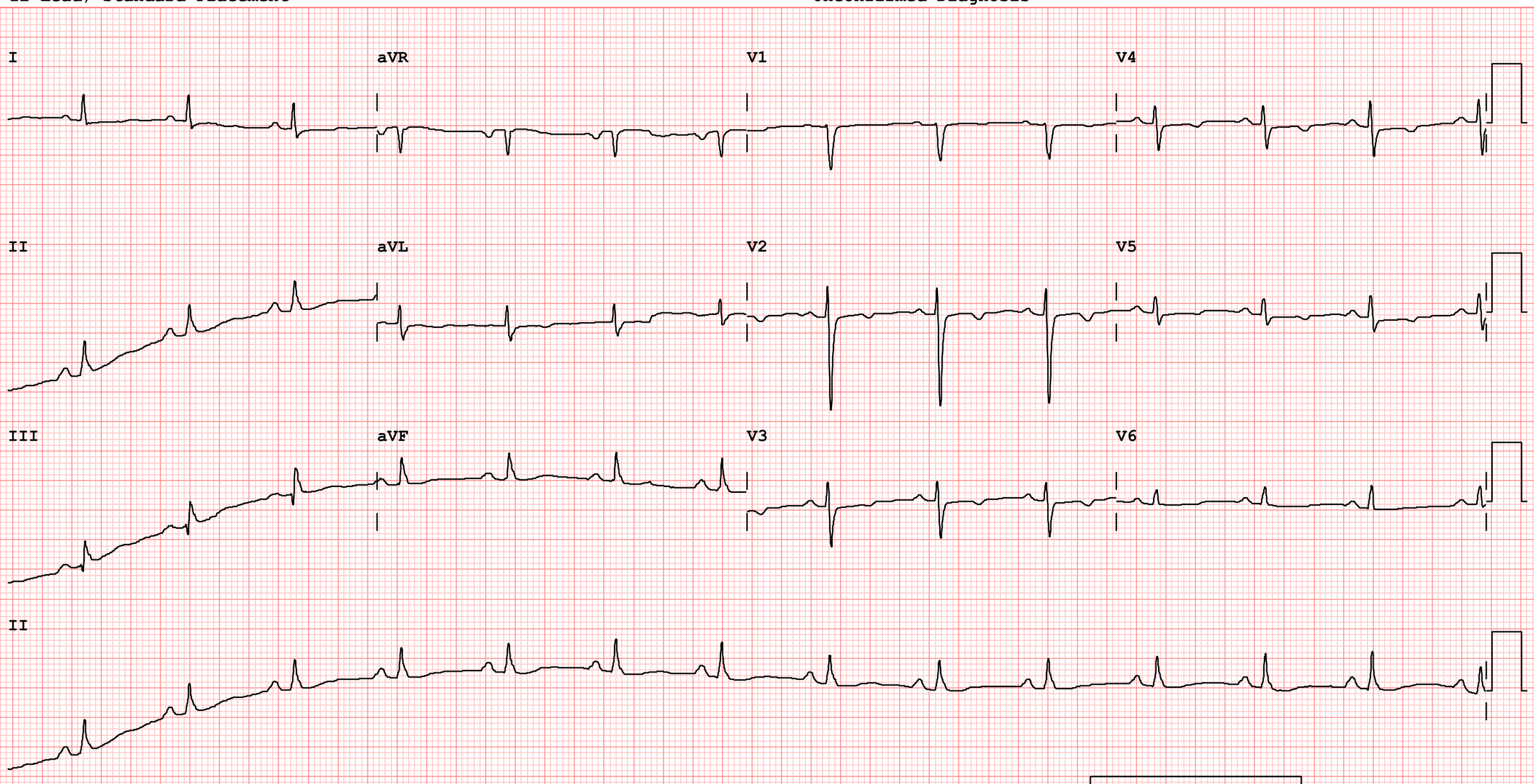
VALIVETI LALITHADEVI 22/05/2024 19:26:33

50 Years Female SRINIVASA HEART CENTRE,HNK,WGL.

Rate	83	. SINUS RHYTHM	normal P axis, V-rate 50- 99
RR	723	. LOW VOLTAGE WITH RIGHT AXIS DEVIATION	low voltage, RAD
PR	147	. BORDERLINE REPOLARIZATION ABNORMALITY	ST dep & abnormal T
QRSD	87	. PROLONGED QT INTERVAL	QTc >510mS
QT	479		
QTcB	563		
QTcF	534		
--AXIS--			
P	66		
QRS	61		
T	159		

- ABNORMAL ECG -

12 Lead; Standard Placement Unconfirmed Diagnosis



Device: Speed: 25 mm/sec Limb: 10 mm/mV Chest: 10.0 mm/mV F 60~ 0.15-150 Hz 100B CL P?